CAROTID IMT EXAMINATION REPORT

SAMPLE

Name	**DEMO IMT-HIGH**			**Scan Date**	2005/11/20				
ID	002	**DOB**		**Age**	53	**Gender**	Female	**Race**	Caucasian
Address	Anytown, USA								

Physician(s):	
Sonographer(s):	**Alice**
Report Prepared By:	
Signature:	

IMT MEASUREMENT FOR THE LEFT SIDE CAROTID:

CAROTID SEGMENT	MEAN IMT (MM)	MAXIMUM IMT (MM)	PLAQUE?	COMMENT
Common	Near: 0.83 Far: 0.78	Near: 1.07 Far: 0.88		IMT at 89th percentile of women at this age. Estimated Vascular Age: 73 yr
Bifurcation	Near: 1.11 Far: 0.87	Near: 1.63 Far: 1.40		IMT at 76th percentile of women at this age. Estimated Vascular Age: 67 yr
Internal	Far: 0.81	Far: 1.16		IMT at 82nd percentile of women at this age. Estimated Vascular Age: 89 yr

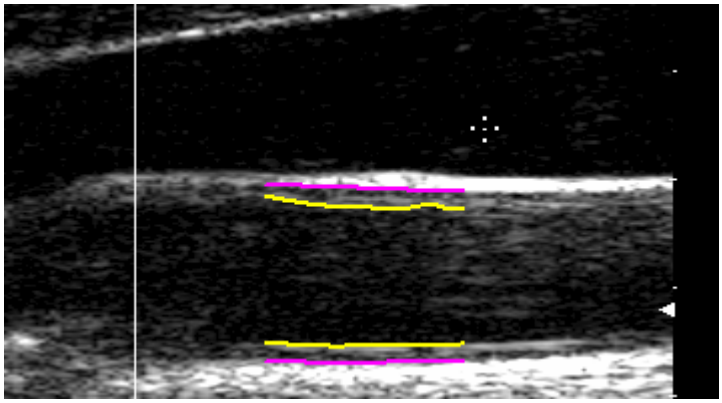

CAROTID SNAPSHOT: LEFT COMMON
Snapshot taken from study: Left-Common, at frame 1 of 1.

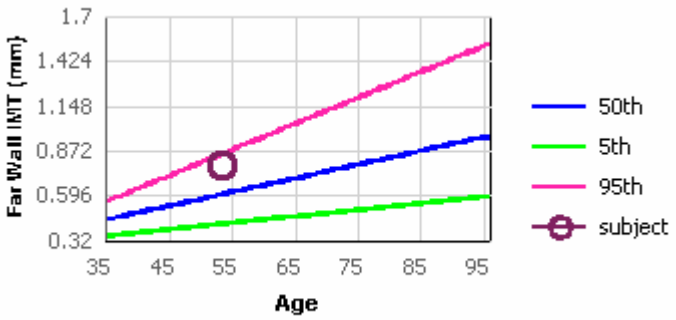

FEMALE'S LEFT COMMON CAROTID IMT-FOR-AGE PERCENTILE*
IMT curves top to bottom: the 95th, the 50th, and the 5th percentile in general population.

* ARIC Study: Bond, M.G et al.: High resolution B-mode ultrasound scanning methods in the Atherosclerosis Risk in Communities study (ARIC). J. Neuroimaging, p.68-73, 1991.

OTHER RECOMMENDATIONS / REFERRALS

[Dr. Name] [Dr. Name] [Dr. Name] [Dr. Name] [Dr. Name] [ARNP Name] [ARNP Name]